

112

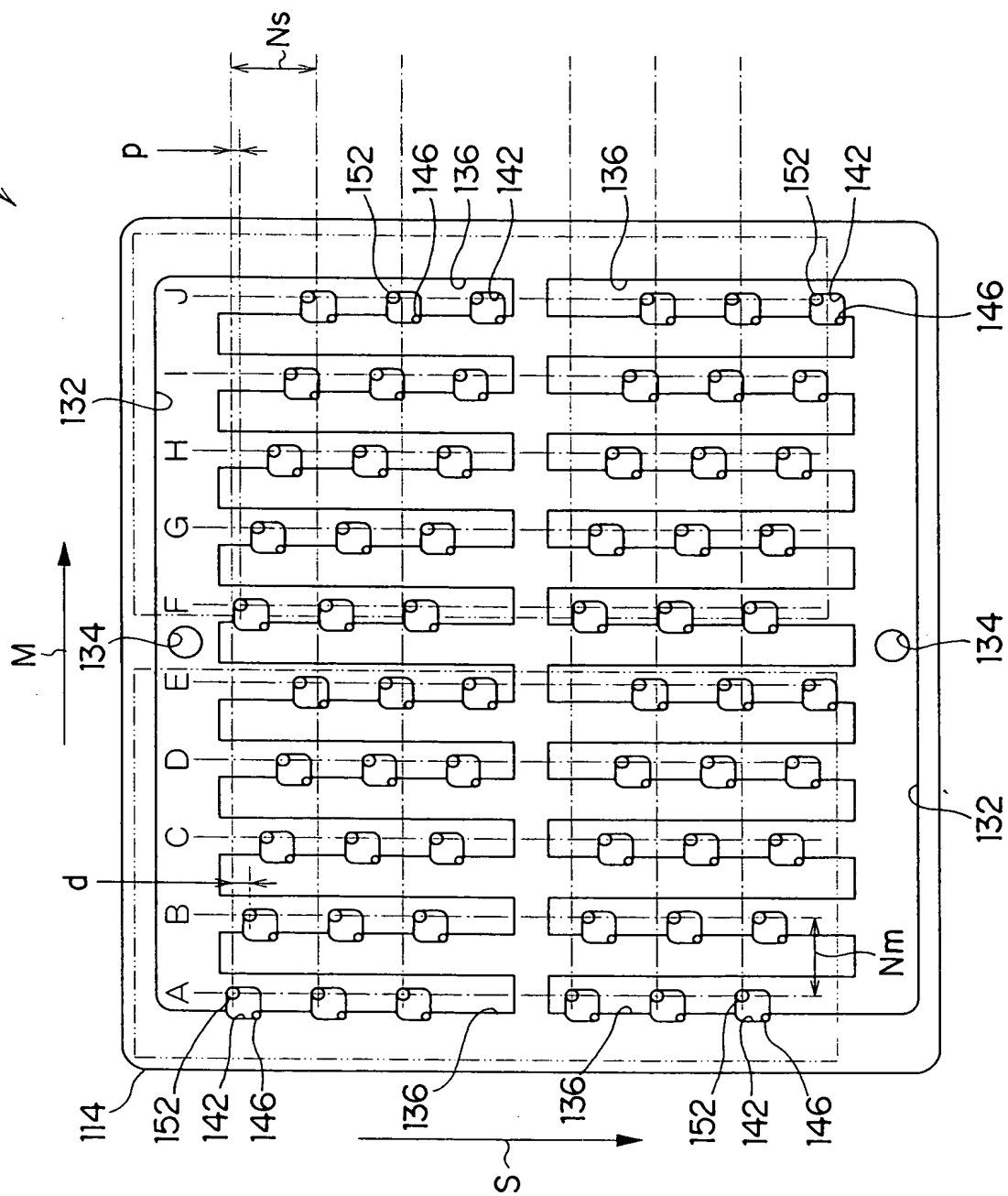

FIG.2

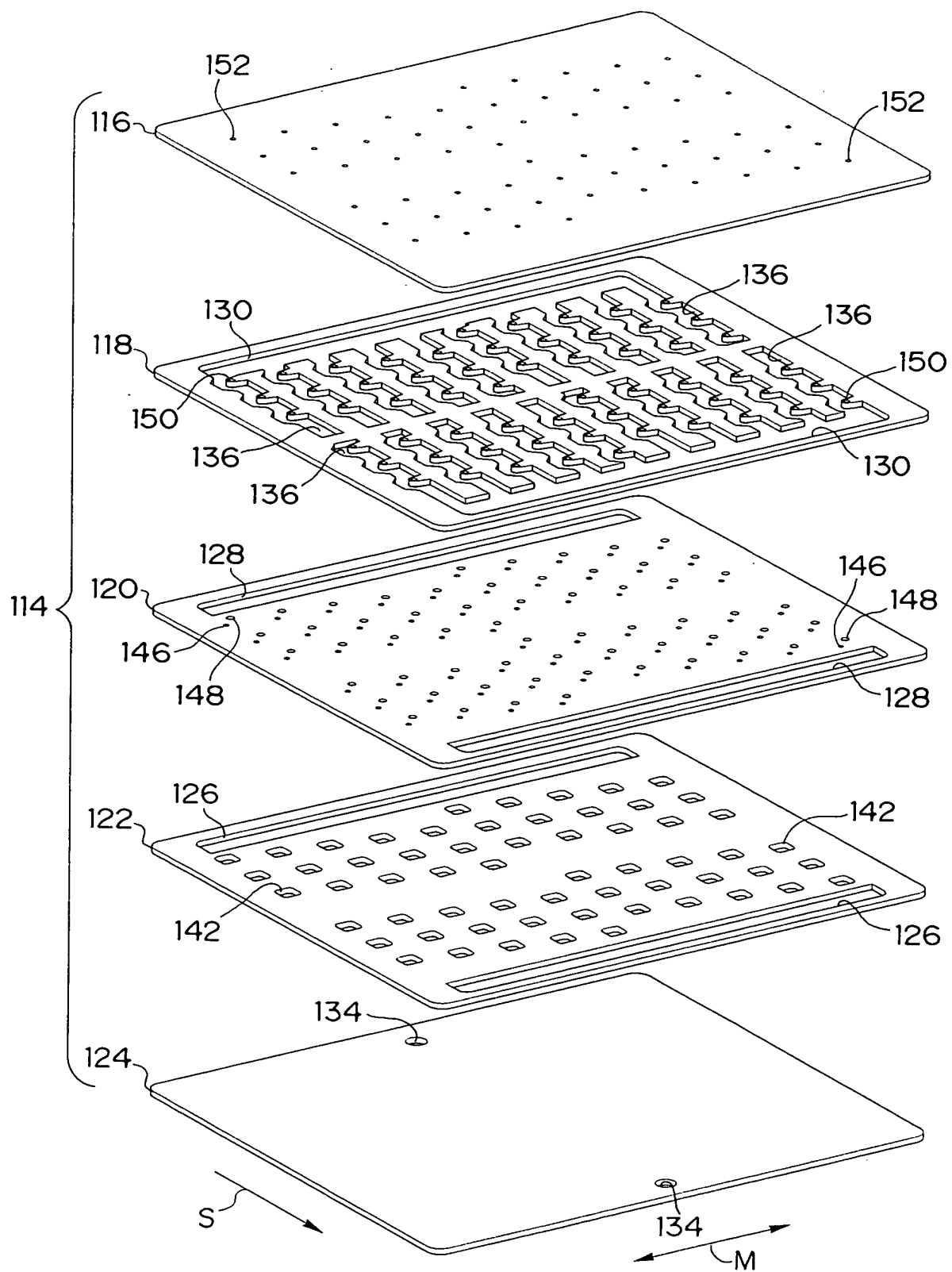

FIG.3

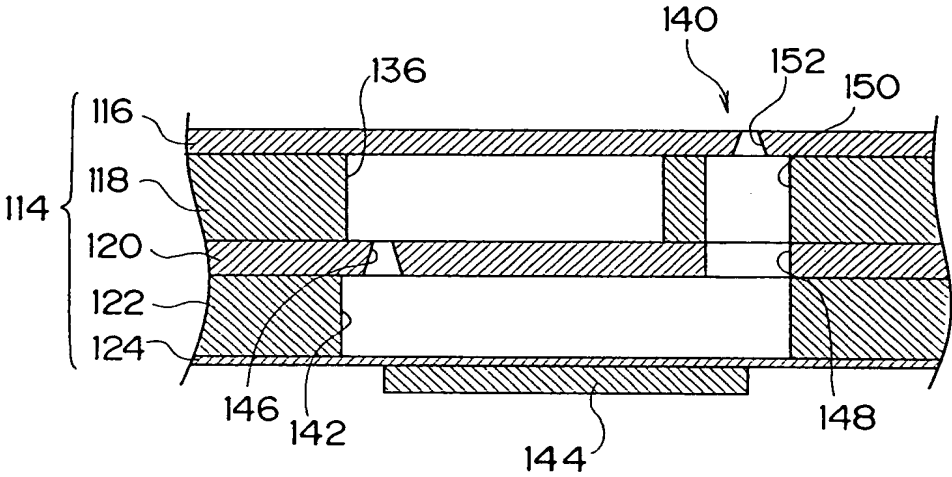

FIG.4



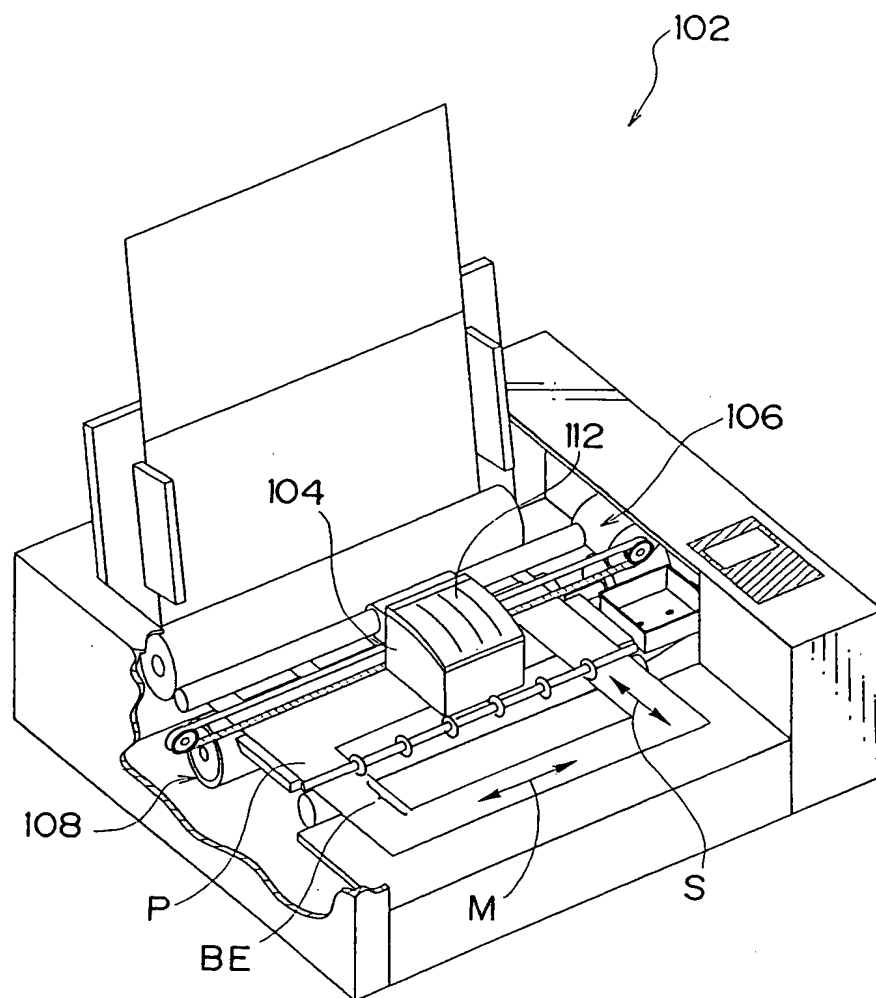

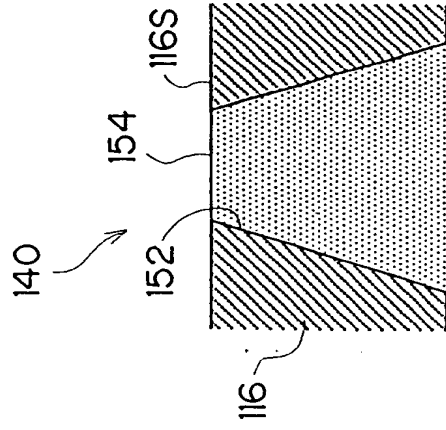

FIG. 5A

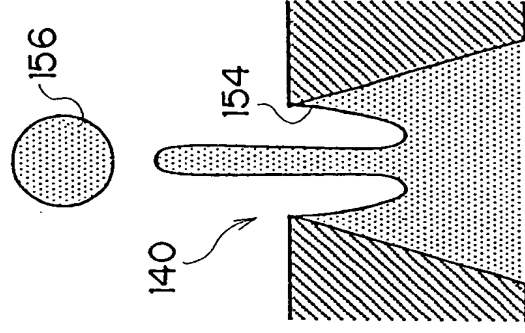

FIG. 5B

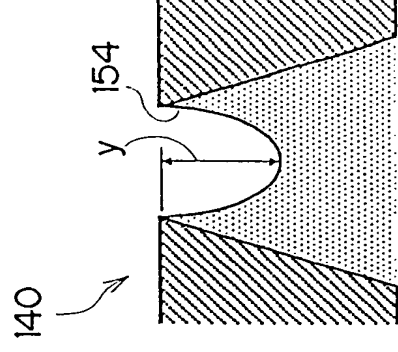

FIG. 5C

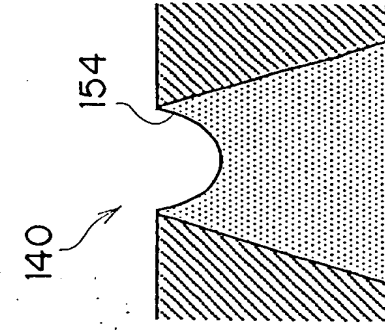

FIG. 5D

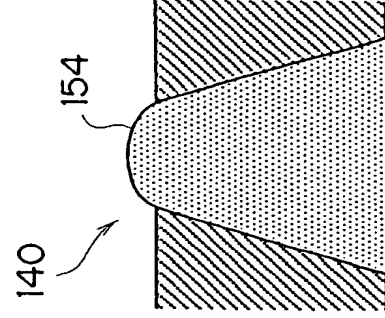

FIG. 5E

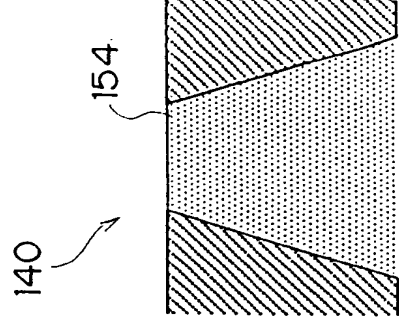

FIG. 5F

FIG.6

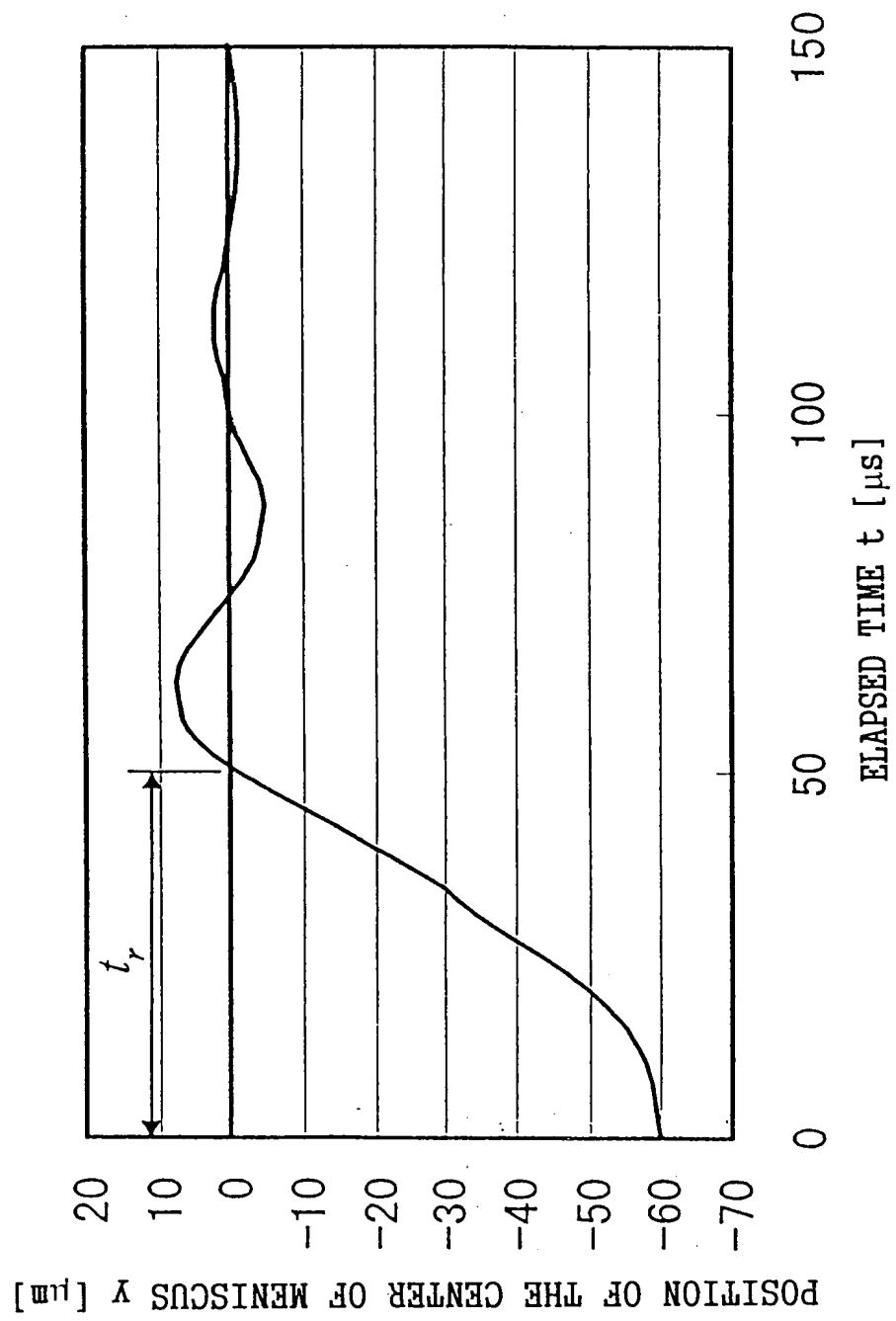

FIG.7

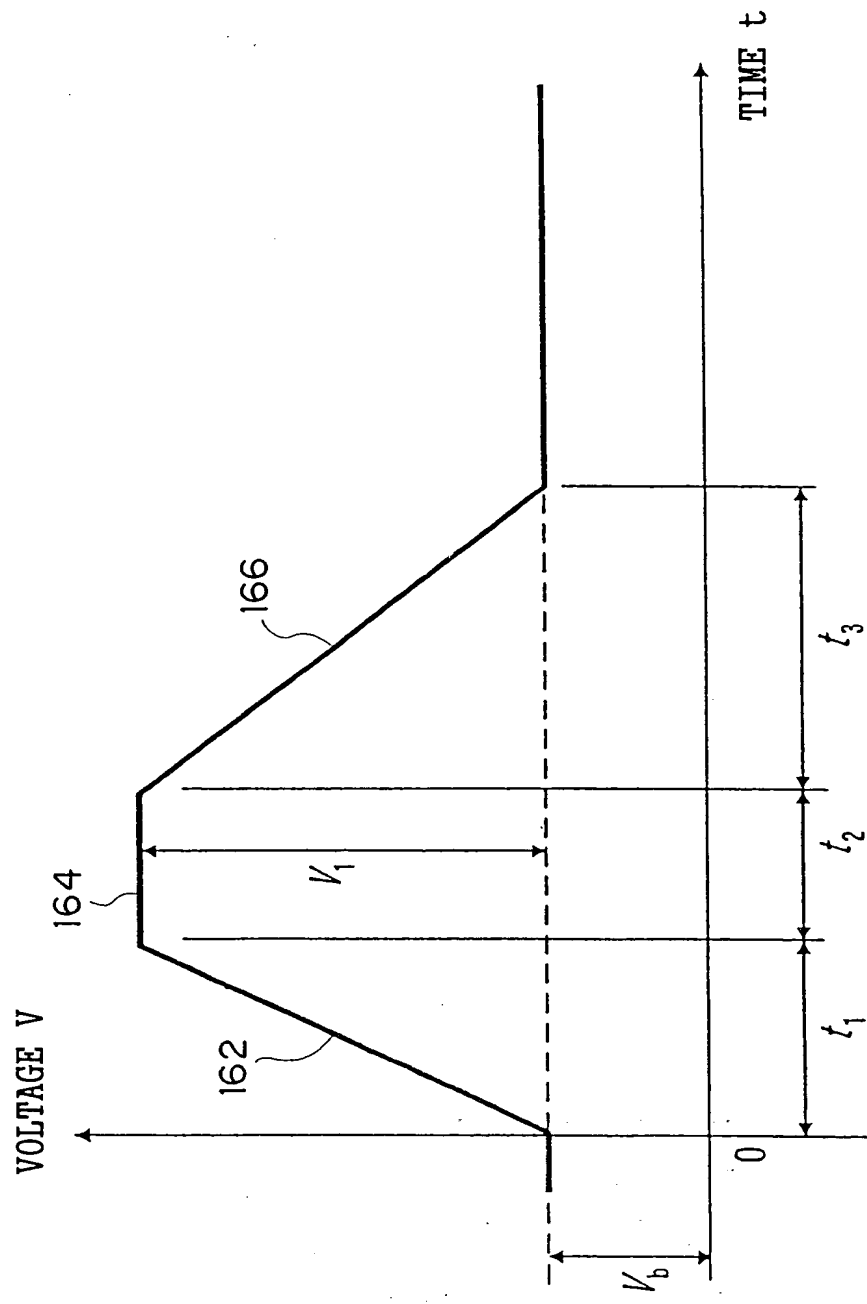

FIG.9

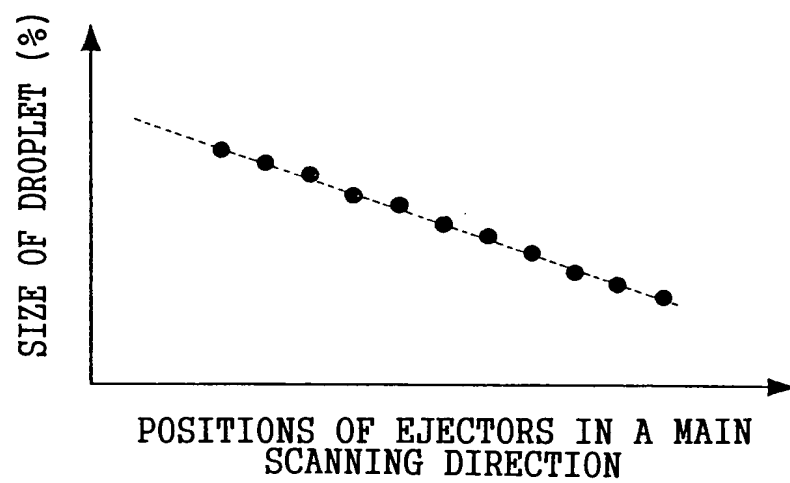

FIG.10

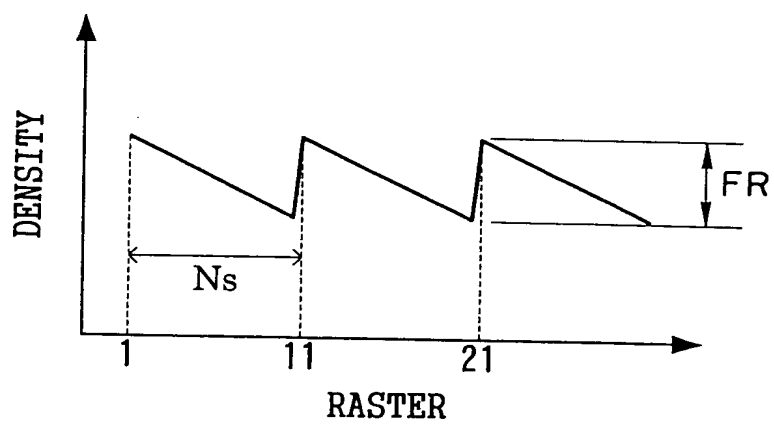

FIG.11

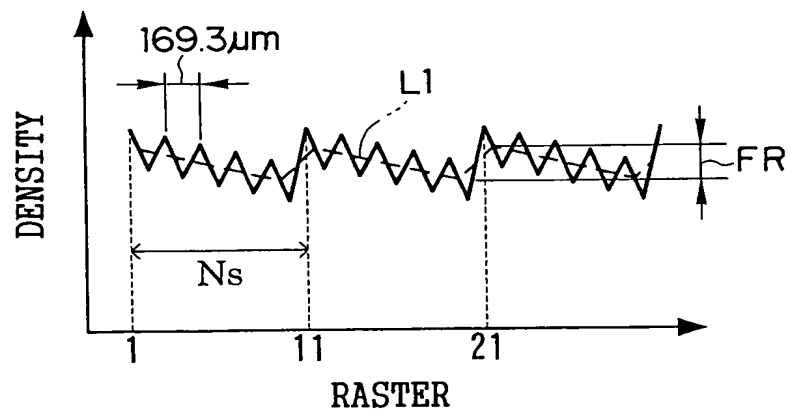

FIG.12A

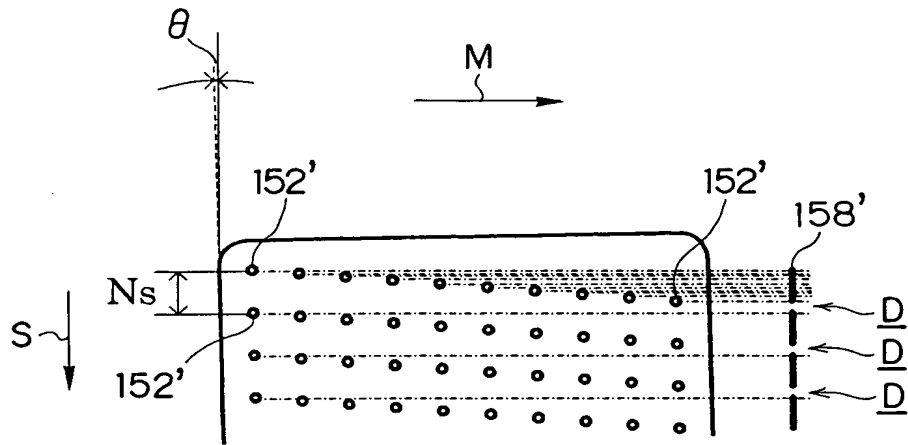

FIG.12B

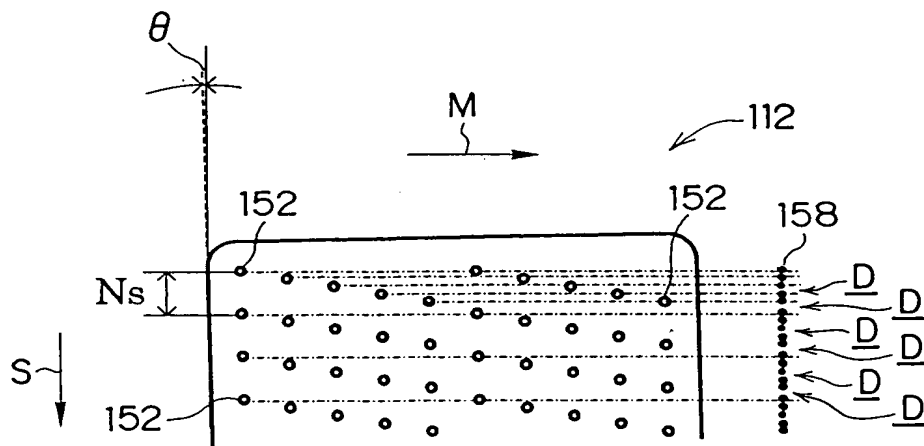

FIG.13

FIG.14A

FIG.14B

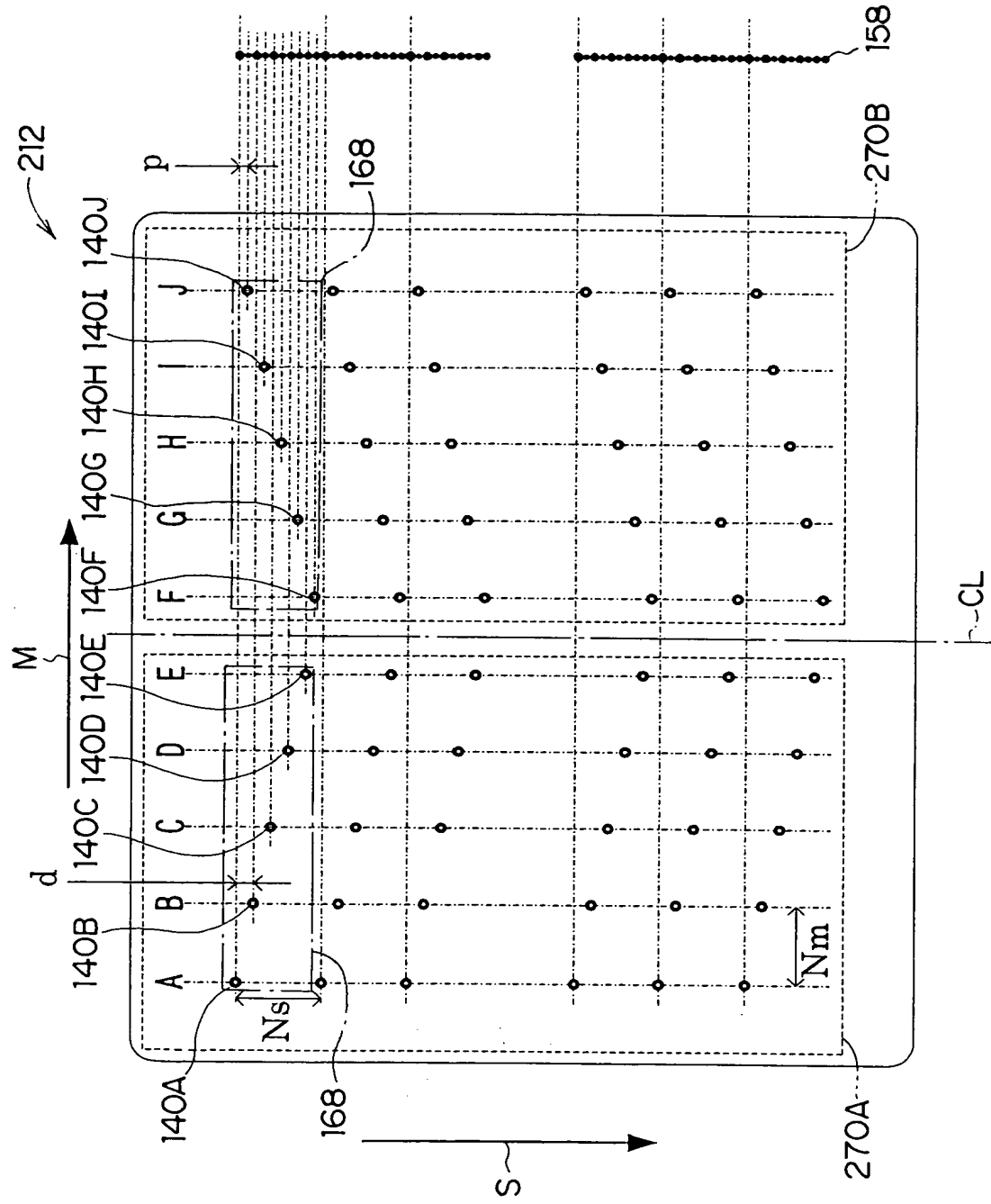

FIG.15

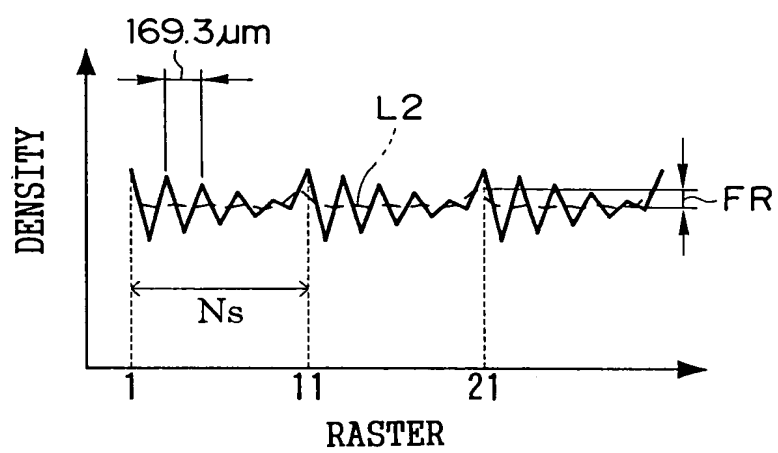

FIG. 16A

FIG. 16B

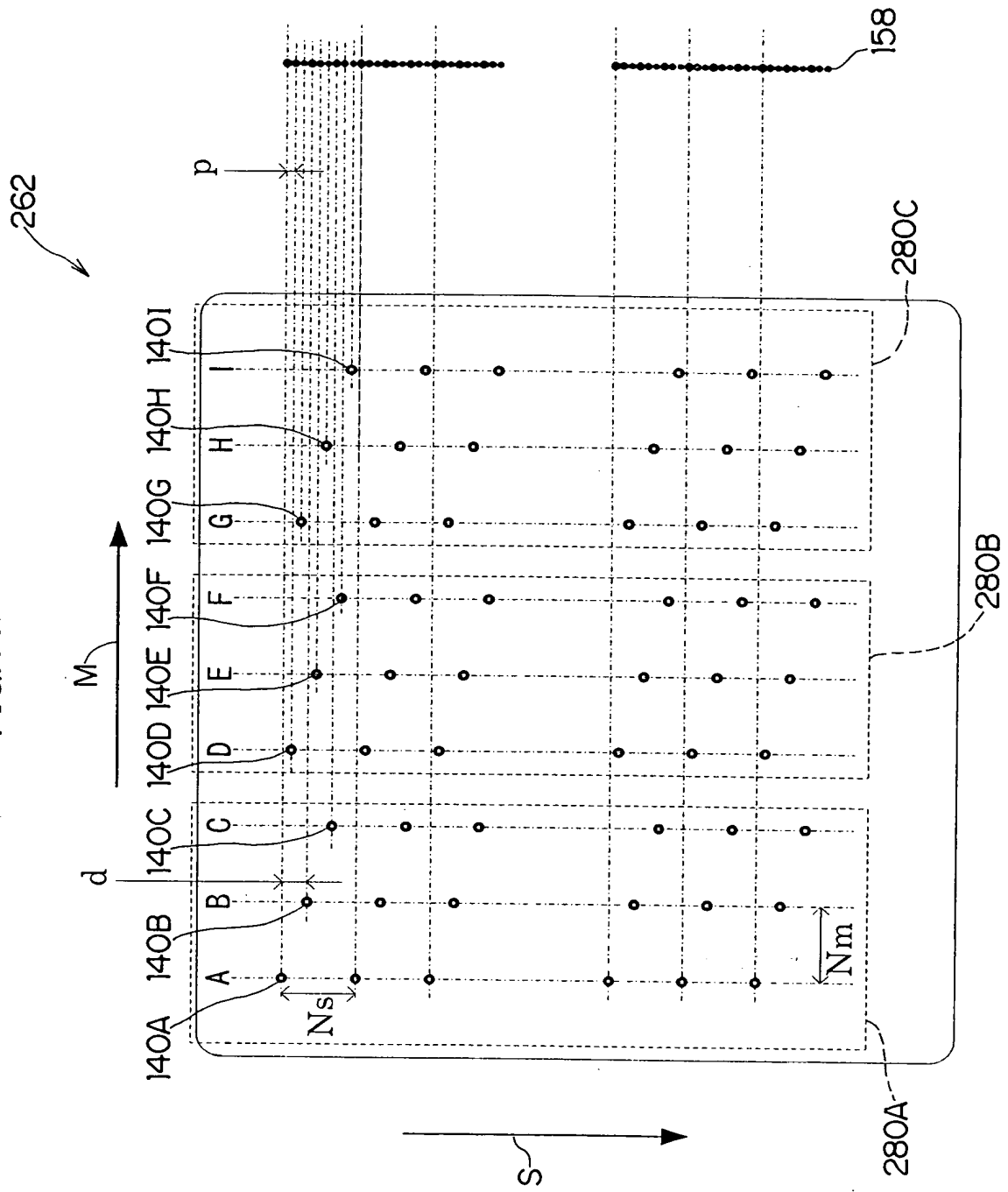

FIG.17

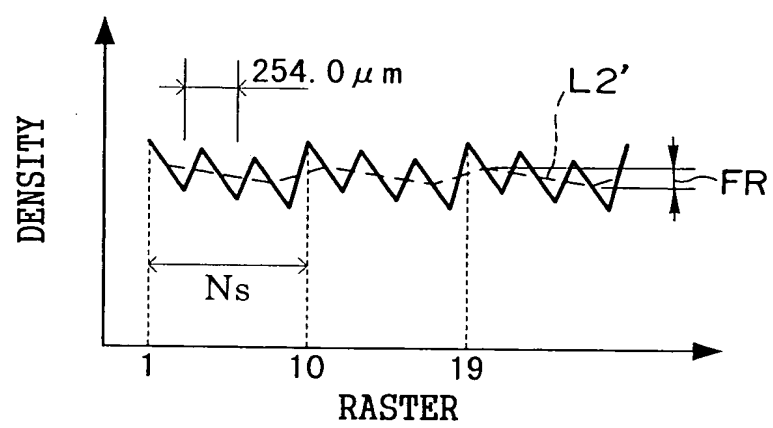

FIG. 18A

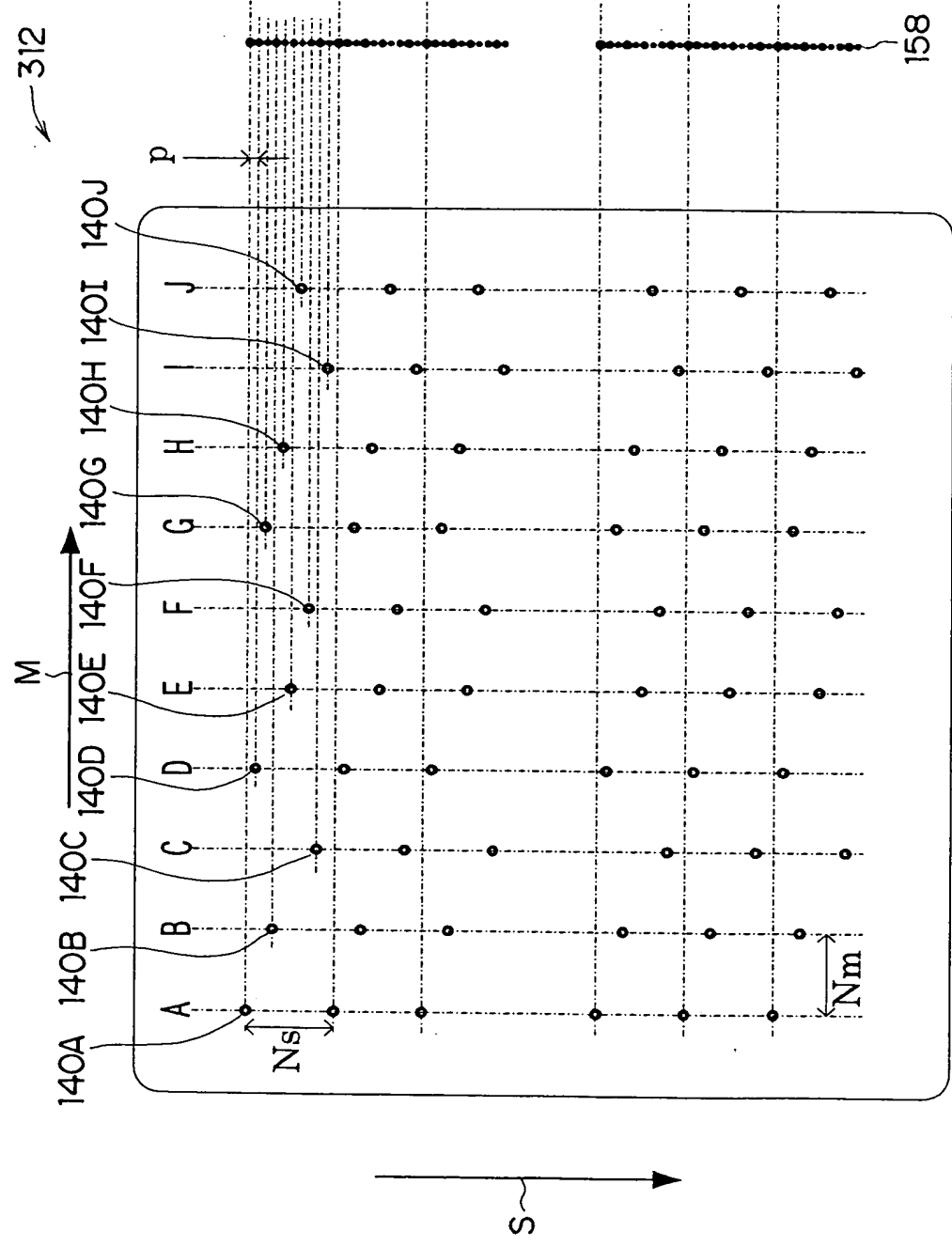

FIG. 18B

FIG.19

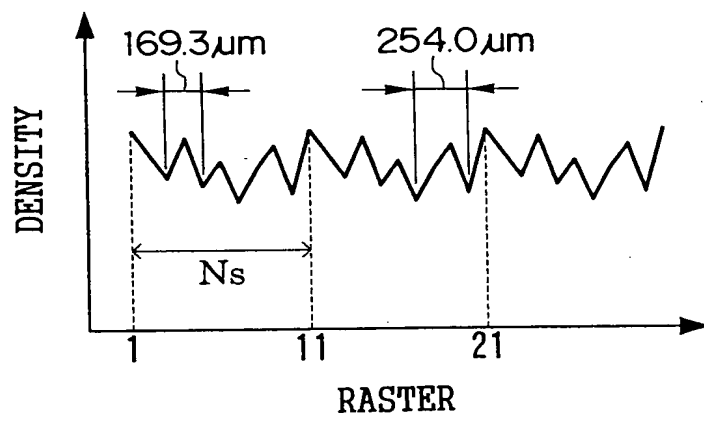

FIG.20A

FIG.20B

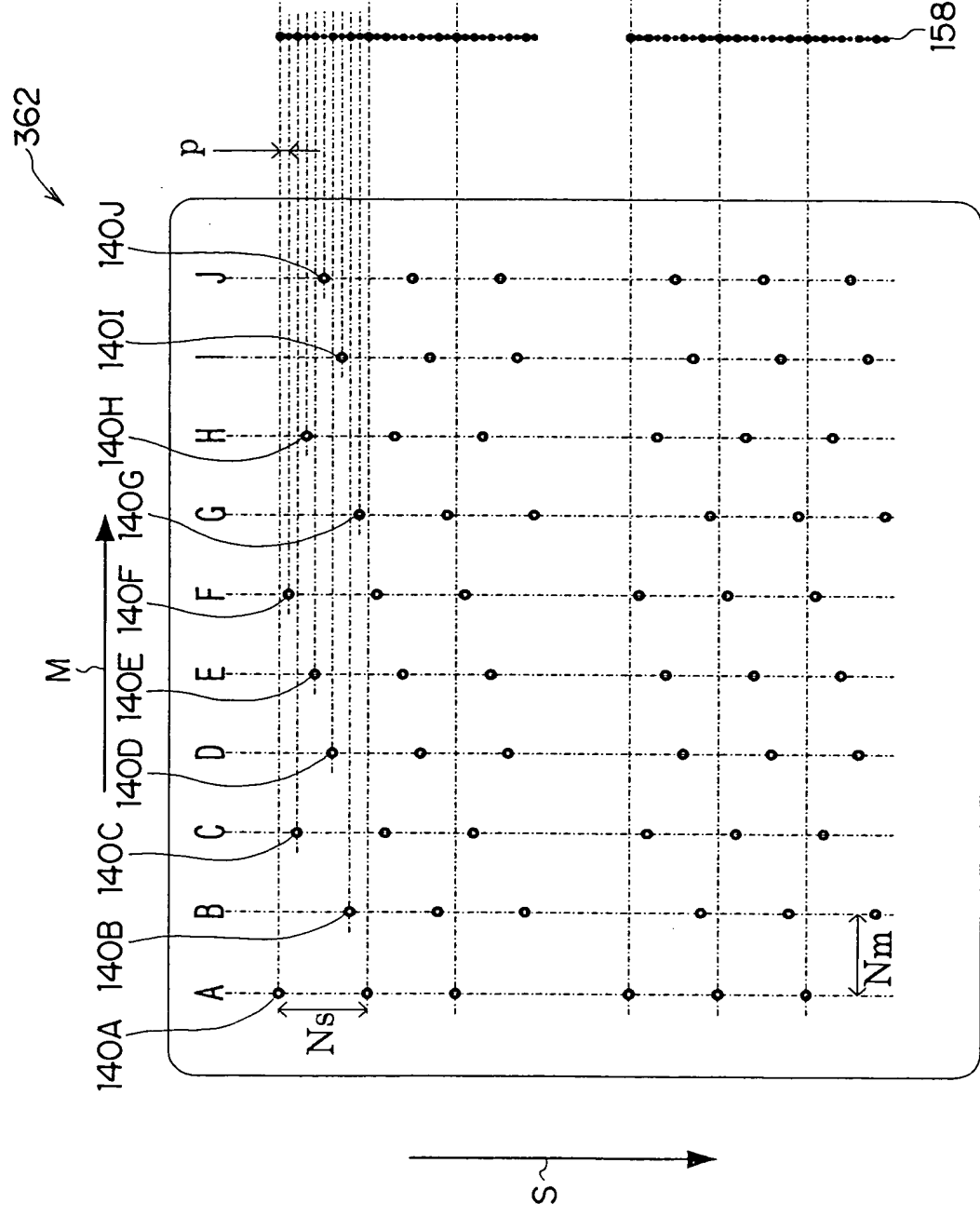

FIG.21

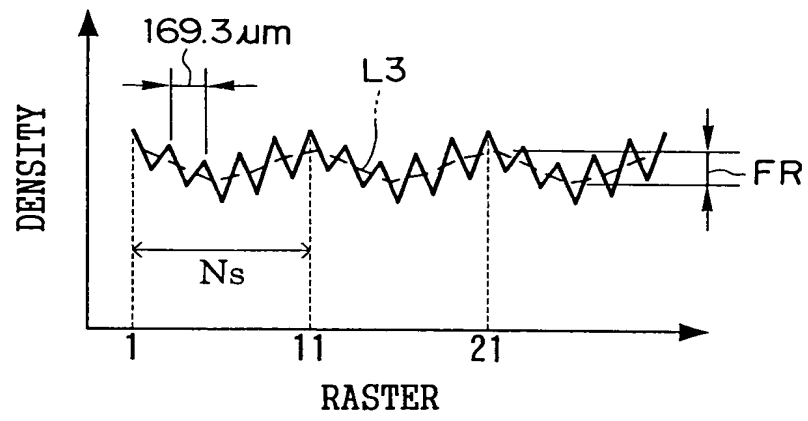

FIG.22A

FIG.22B

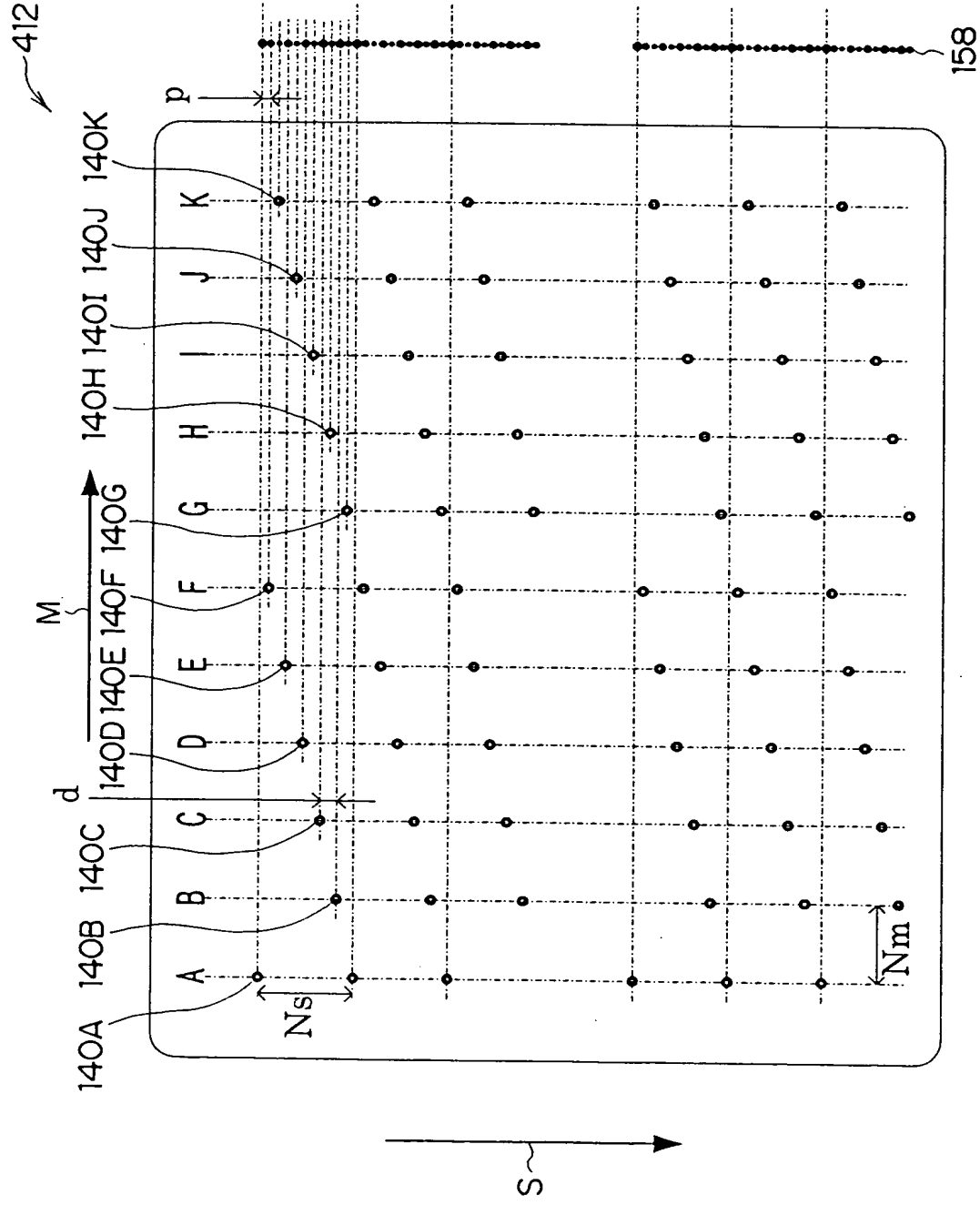

FIG.23

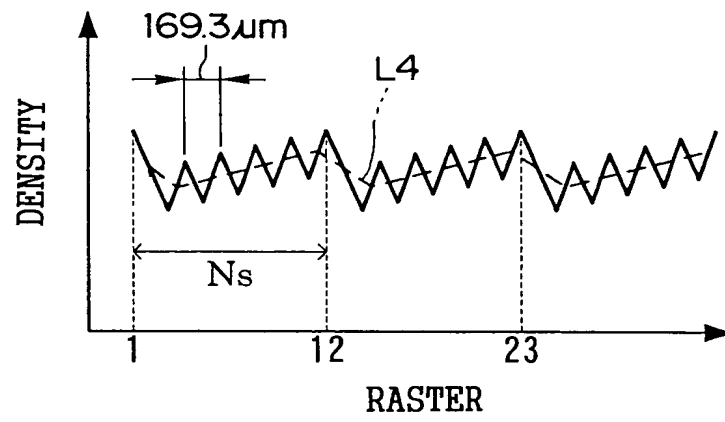

FIG.24

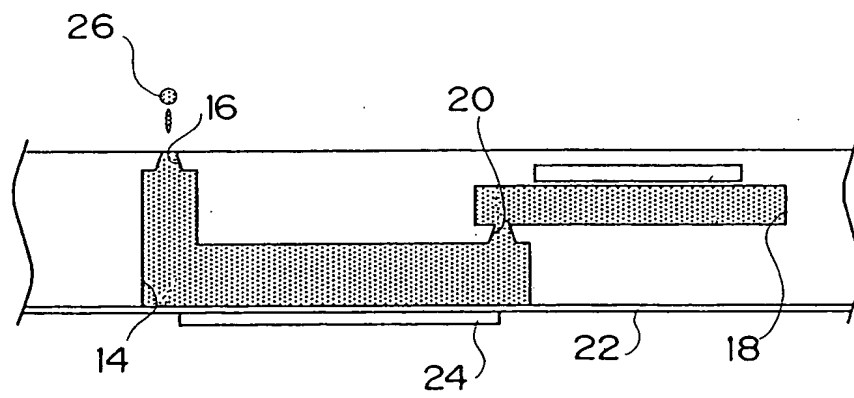

FIG.25

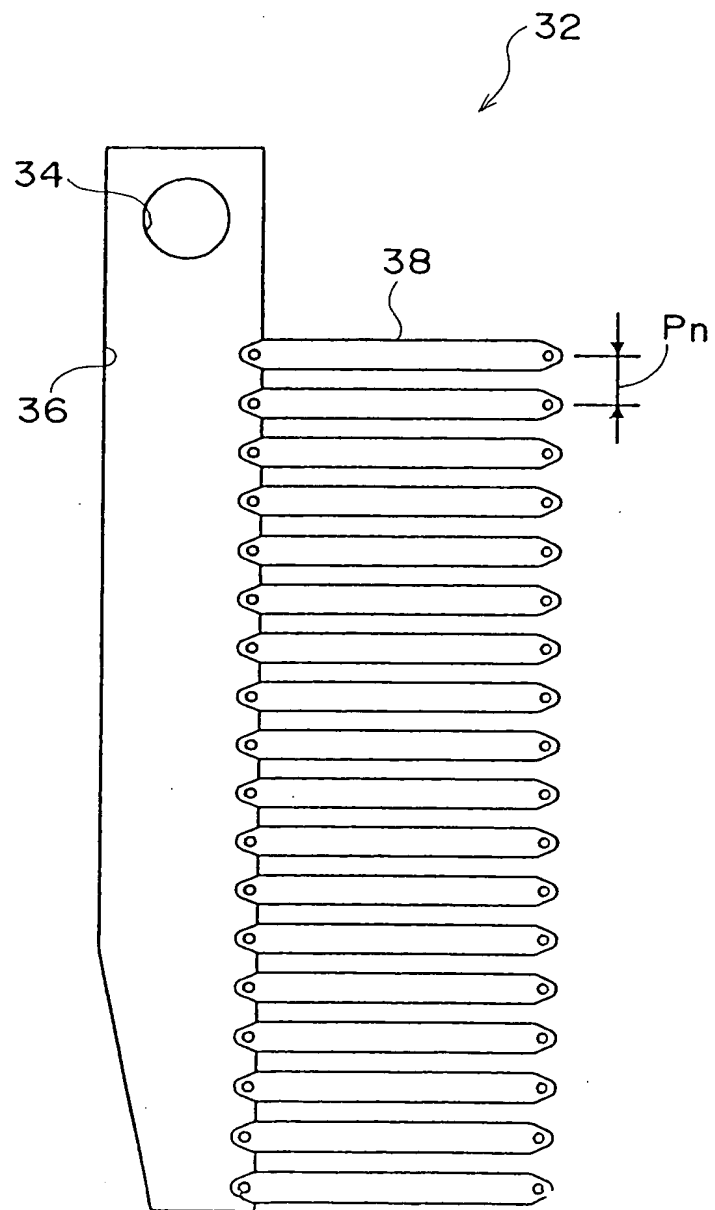

FIG.26A

FIG.26B

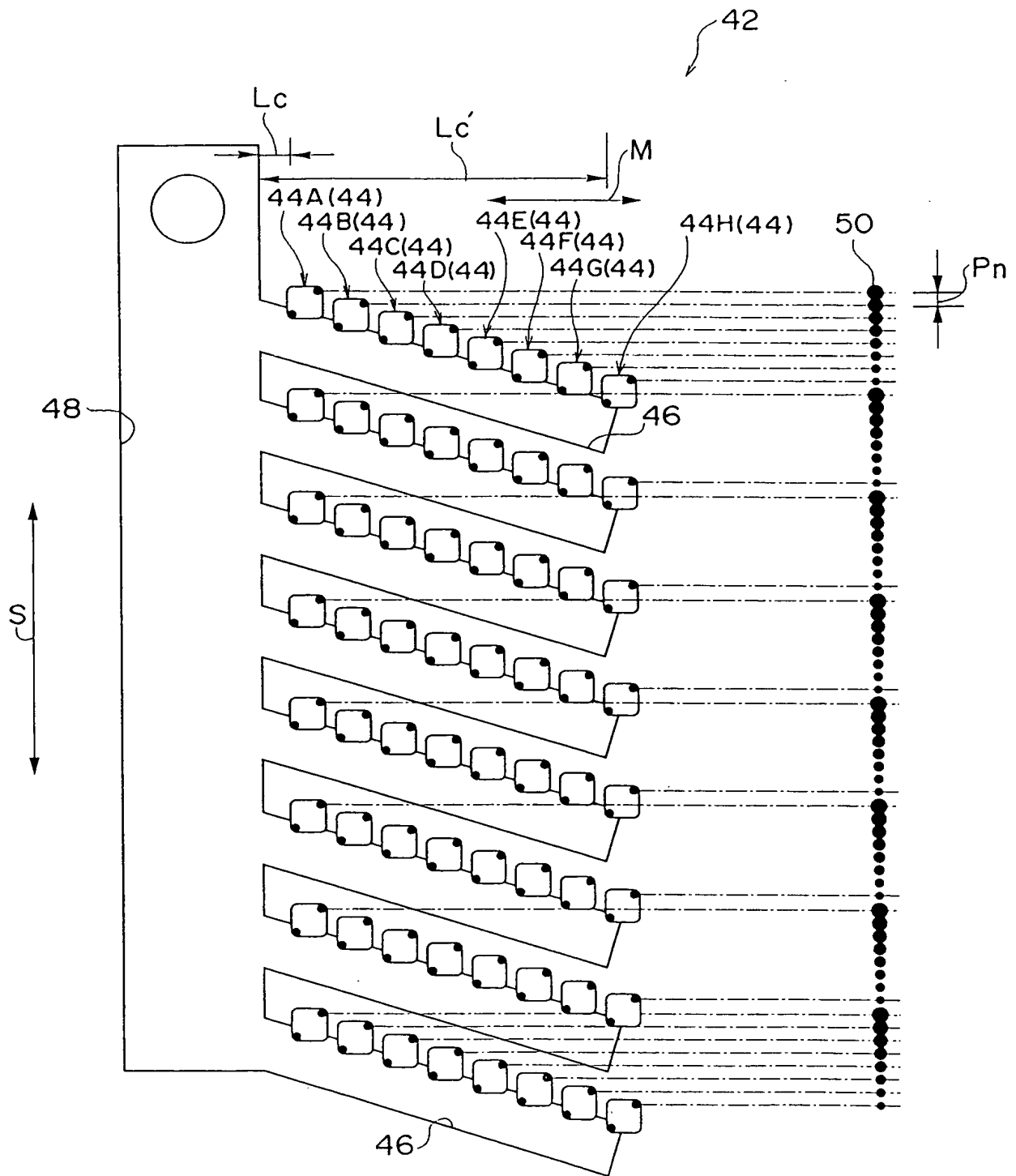

FIG.27A

FIG.27B

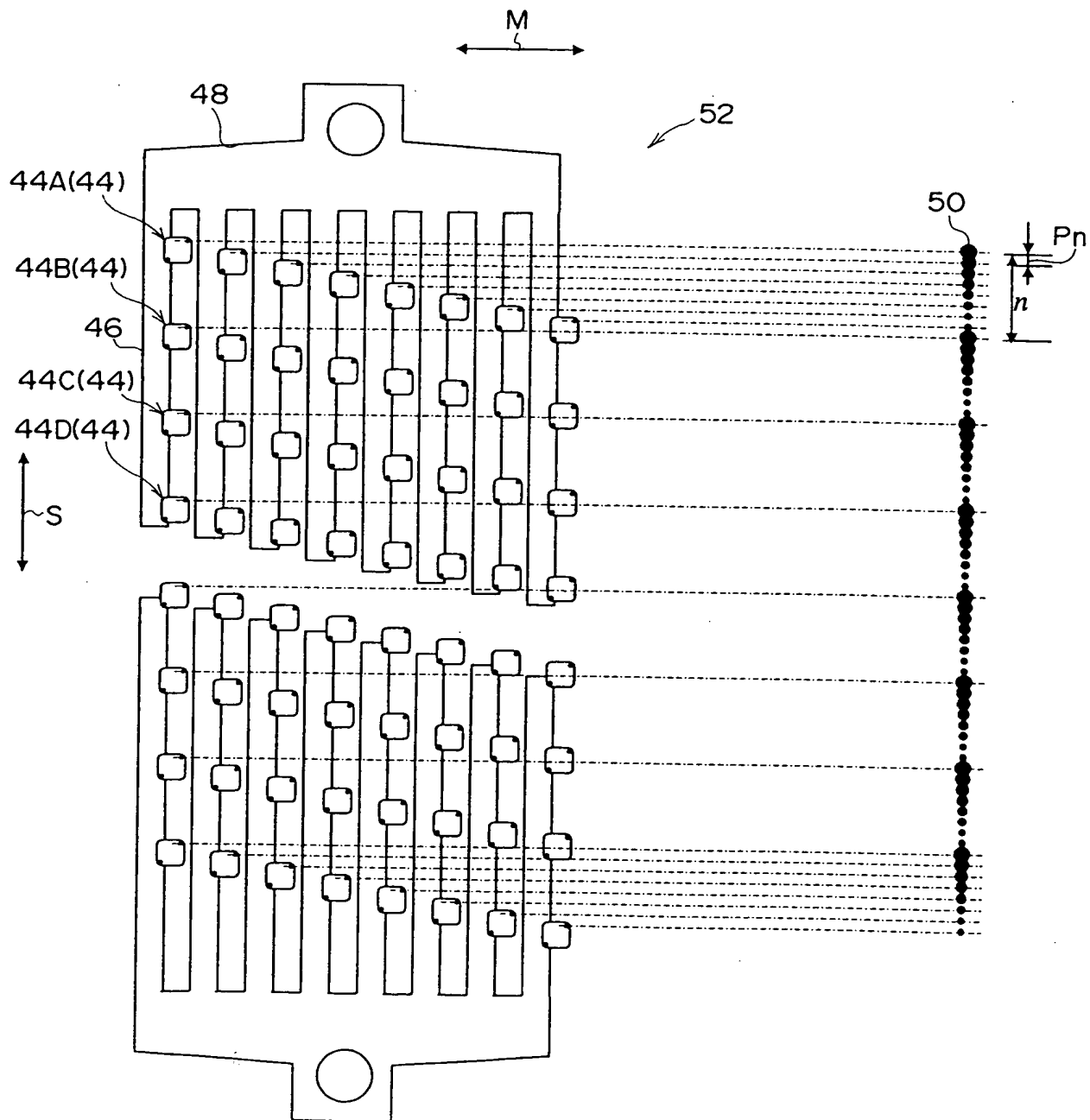

FIG.28A

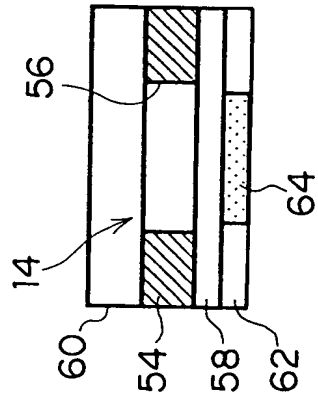

FIG.28B

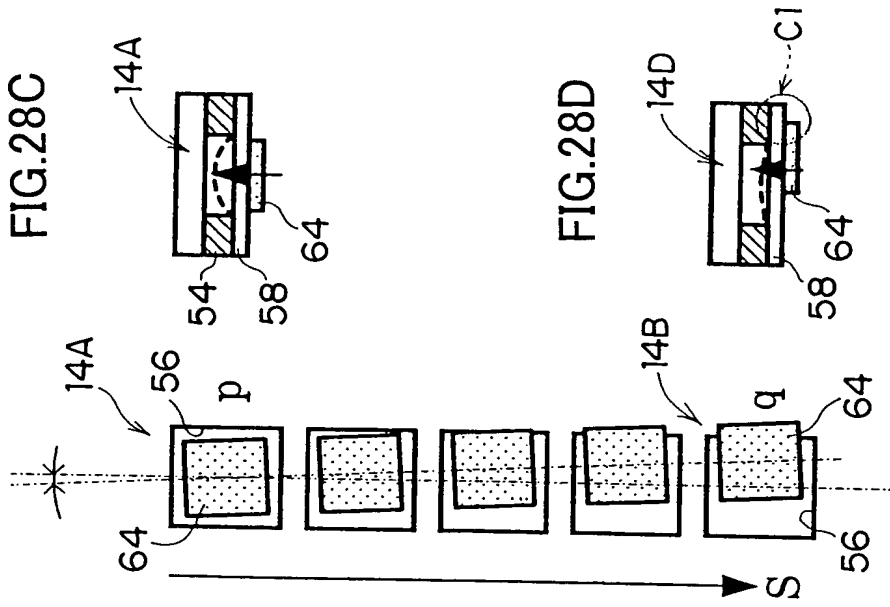

FIG.29

